

## REVISTA ESPAÑOLA DE ARTROSCOPIA Y CIRUGÍA ARTICULAR



Asociación Española de Artroscopia

Vol. 30. Issue. 3. No. 80. December 2023 ISSN: 2386-3129 (printed) 2443-9754 (online)

### **Review article**

# Patellar tendinopathy: a practical consensus guide for choosing the best treatment

I. De Rus Aznar<sup>1,</sup>, L. E. Cuadrado Rubio<sup>2</sup>, I. Fernández-Kelly Rodríguez-Marqués<sup>3</sup>, D. González Martín<sup>4,5</sup>, J. Salvador Marín<sup>6</sup>, J. Fraga Vicandi<sup>7</sup>, F. Abat González<sup>8,9</sup>

<sup>1</sup> Department of Traumatology and Orthopedic Surgery. Clinica CEMTRO. Madrid

- <sup>2</sup> Hospital Universitario Santa Cristina. Madrid
- <sup>3</sup> Hospital Universitario General de Villalba. Madrid
- <sup>4</sup> Department of Traumatology and Orthopedic Surgery. Clínica Origen-Grupo Recoletas. Valladolid
- <sup>5</sup> Universidad Europea Miguel de Cervantes. Valladolid.
- <sup>6</sup> Knee Unit. Hospital General Universitario de Alicante Doctor Balmis. Alicante
- <sup>7</sup> Lower Limb Unit. Hospital Fraternidad-Muprespa-Habana. Madrid
- <sup>8</sup> Department of Sports Traumatology. ReSport Clinic. Barcelona
- <sup>9</sup> Universidad de Ciencias de la Salud Blanquerna-Ramón Llull. Barcelona (Spain)

#### **Correspondence:**

Dr. Ignacio De Rus Aznar **E-mail:** iderus@hotmail.com Received 30 November 2022 Accepted 23 June 2023 Available online: December 2023

#### ABSTRACT

Patellar tendinopathy is characterized by anterior knee pain fundamentally located in the lower pole of the patella. This degenerative condition is mainly caused by repeated movements that generate excessive loading of the tendon, particularly during sports activities characterized by rapid changes in direction, jumping and running, such as volleyball, basketball or soccer. Patellar tendinopathy accounts for 30-45% of all lesions experienced by jumping athletes, causing inactivity periods of as long as 6 months. Although conservative management is accepted to be the first line treatment option, it comprises a number of different alternatives, with heterogeneous mechanisms of action and duration, as well as variable effectiveness and levels of evidence. Likewise, it is difficult to find treatment protocols that serve as a guide to the management of this disease in the context of clinical practice. When conservative management fails, both open and arthroscopic surgery have been described for the treatment of these disorders, with variable techniques and consistent outcomes. The present study offers a narrative review of the most common

treatment options and their mechanisms of action, and details the available level of evidence for their application. Lastly, a grade of recommendation is provided for each of them.

#### RESUMEN

Tendinopatía rotuliana: una guía práctica de consenso para la elección del mejor tratamiento

La tendinopatía rotuliana cursa como un cuadro de dolor anterior de rodilla localizado fundamentalmente en el polo inferior de la patela. La causa principal de esta condición degenerativa son los movimientos repetitivos que generan una carga excesiva del tendón, particularmente durante los deportes que impliquen cambios rápidos de dirección, saltos y carreras, como voleibol, baloncesto o fútbol. Representa hasta un 30-45% de las lesiones que sufren los atletas involucrados en deportes de salto, con tiempos de inactividad que pueden alcanzar los 6 meses. Aunque se acepta que el manejo conservador debe suponer la primera línea de tratamiento, existen diferentes alternativas dentro de este, con mecanismos de acción y duración heterogéneos, así como efectividad y niveles de evidencia variables. Asimismo, es difícil encontrar protocolos de tratamiento que sirvan de guía para el manejo de esta patología durante la práctica clínica. Cuando fracasa el tratamiento conservador, se ha descrito la cirugía tanto abierta como artroscópica para el tratamiento de esta patología, con técnicas variables y resultados consistentes.



https://doi.org/10.24129/j.reacae.30380.fs2211023

© 2023 Fundación Española de Artroscopia. Published by Imaidea Interactiva in FONDOSCIENCE® (www.fondoscience.com). This is an Open Access article under license CC BY-NC-ND (www.creativecommons.org/licenses/by-nc-nd/4.0/).

It is seen that physical therapy based on supervised exercises should constitute the basis of treatment. However, when this strategy fails, it seems advisable to offer the patient an invasive technique aimed at favoring the mechanisms of tendon repair - reserving surgery for refractory cases, since there is a lack of quality comparative studies allowing generalization of its use.

**Key words:** Tendinopathy. Patellar. Sonosurgery. Arthroscopy. Eccentric.

El objetivo de este trabajo es realizar una revisión narrativa para exponer las alternativas de tratamiento más habituales, su mecanismo de acción, así como detallar el nivel de evidencia disponible para su aplicación y, finalmente, emitir un grado de recomendación para cada uno de ellos.

Se pone de manifiesto que la terapia física basada en un programa de ejercicios supervisados ha de suponer la base del tratamiento; no obstante, cuando esta fracasa, parece indicado proporcionar al paciente una técnica invasiva orientada a favorecer los mecanismos de reparación tendinosos, reservando la cirugía para aquellos casos recalcitrantes, puesto que se carece de estudios comparativos de calidad que permitan universalizar su uso.

**Palabras clave:** Tendinopatía. Rotuliano. Sonocirugía. Artroscopia. Excéntricos.

#### Introduction

Patellar tendinopathy is characterized by anterior knee pain fundamentally located in the lower pole of the patella<sup>(1)</sup>, in the deep portion of the tendon. It accounts for 30-45% of all lesions experienced by jumping athletes, causing inactivity periods of as long as 6 months<sup>(2)</sup>. Conservative management constitutes the first line treatment option. When conservative management fails, open, arthroscopic and ultrasound-guided surgery have been described<sup>(3)</sup> for the treatment of these disorders, with variable techniques and consistent outcomes<sup>(4)</sup>.

However, the literature describes treatment options with different mechanisms of action and degrees of effectiveness that complicate decision making in daily clinical practice<sup>(5,6)</sup>.

The present study describes the most common treatment options, detailing the level of evidence for their application, and finally offers a grade of recommendation for each of them, from the Muscle and Tendon Injuries Working Group (Grupo de Estudio de Lesiones Músculo Tendinosas [GELMUT]) of the Spanish Association of Arthroscopy (Asociación Española de Artroscopia [AEA])(Table 1).

For this purpose, a narrative review of the scientific literature has been made, involving a search of the PubMed and Cochrane databases using the keywords "patellar tendinopathy treatment". The citation of an article required it to meet the following criteria: an original paper, in English / Spanish, with description of the results of the intervention based on a validated scale and/ or the contribution of data of historical value for understanding of the therapeutic technique. On the other hand, in order to establish the recommendations, selection was made of articles with a Jadad score of >  $3^{(7)}$ , and the scale suggested by *The Journal of Bone and Joint Surgery* (JBJS)<sup>(6)</sup> was used to generate the grades of recommendation. This scale establishes grade A for recommendations based on

Table 1. Treatment alternatives in patellar tendinopathy.					
Treatment	Mechanism	Level of evidence	Grade of recommen- dation		
Physical therapy	Neovessels	2	А		
Sclerotherapy	Endothelial damage	3	I		
Prolotherapy	Dehydration	3	I		
USGET	Inflammation	1+	В		
ECSW	Mechanical + biological	1-	D		
HVIGI	Neovessels	1+	B/C		
Corticosteroids	Antiinflammatory	4	D		
Hyaluronic acid	Regeneration / nociceptive	1-	C		
PRP	Healing mediators	1-	C		
MSC	Immune modulation / trophic	4	C		
Surgery	Excision tendinosis	3	C		

Levels of evidence 1- are not used for establishing the grade of recommendation

Grade of recommendation I: insufficient; HVIGI: high volume infiltration; MSC: mesenchymal stem cells; ECSW: extracor-

poreal shockwaves; PRP: platelet rich plasma; USGET: ultrasound-guided galvanic electrolysis

consistent level I studies that generate good evidence in favor or against a given intervention; grade B for recommendations based on level II or III studies that generate sufficient evidence in favor or against; grade C when the available evidence is conflictive or of poor quality, based on level IV or V studies; and grade I when there is not enough evidence to offer a grade of recommendation.

#### **Physical therapy**

Physical therapy constitutes the first line treatment option for tendinopathy<sup>(9)</sup>. In this context, protocols involving eccentric loading exercises, initially described by Stanish et al.<sup>(10)</sup>, are the most widely used strategy.

It has been postulated the eccentric exercises could induce metabolic changes in the tendon by interrupting neovascular blood flow, and thus lead to clinical improvement. However, within dynamic loading, no differences in cellular changes are observed between healthy tenocytes subjected to concentric or eccentric loading<sup>(11)</sup>.

In 2011, Larsson et al. published a systematic review of randomized clinical trials, postulating that there is firm evidence in support of the use of eccentric exercises in the treatment of patellar tendinopathy<sup>(12)</sup>, since statistically significant differences were recorded in 5 of the 7 articles considered to be of high quality, comparing the effectiveness of eccentric treatment versus another treatment modality. However, due to the variability of the clinical trial protocols, no single protocol can be recommended - though it has been suggested that the combination with stretch exercises affords better results than eccentric exercises alone<sup>(13)</sup>.

#### Conclusions and grade of recommendation

Eccentric exercises should be the cornerstone of treatment in patellar tendinopathy. There is strong evidence in favor of the use of such exercises. Stretch and progressive strength exercises combined with eccentric loading could offer greater benefit versus eccentric exercises alone.

Grade of recommendation: A.

#### Sclerotherapy and prolotherapy

Sclerotherapy intends to produce a sclerotizing effect upon the nociceptive nerve endings associated with tendinopathy<sup>(14)</sup>, and on the neovessels that form in hypervascular tendinopathies. Polydocanol, a topical anesthetic that causes endothelial damage on interacting with the lipid layer of the cell membrane, is usually used for this purpose. There are no randomized studies demonstrating its efficacy<sup>(15)</sup>. Furthermore, attributing pain in tendinopathy to the appearance of neovessels is currently subject to controversy<sup>(16,17)</sup>.

On the other hand, prolotherapy involves the injection of hyperosmolar substances, generally dextrose<sup>(17)</sup>, that attract macrophages and granulocytes on damaging the cells through dehydration. The appearance of these cells could favor healing, though the underlying mechanism of action is not fully clear<sup>(18,19)</sup>.

#### Conclusions and grade of recommendation

At present there are not enough studies on sclerotherapy and prolotherapy demonstrating clinical improvement in the treatment of patellar tendinopathy. Their use therefore cannot be recommended.

Grade of recommendation: I.

#### Ultrasound-guided galvanic electrolysis (USGET)

Ultrasound-guided galvanic electrolysis (USGET) involves the application of a non-thermal galvanic current under ultrasound guidance to induce a controlled local inflammatory reaction. It has been reported that the application of electrical fields is associated with elevated collagen synthesis and an increase in intracellular Ca<sup>++(20)</sup>.

Abat et al.<sup>(21)</sup> showed that the combination of USGET with eccentric exercises in the treatment of patellar tendinopathy in 41 patients yielded good outcomes, without recurrences after 10 years of follow-up. In 2016, the same authors published a clinical trial<sup>22</sup> in which 60 patients with patellar tendinopathy were divided into two groups. The first group underwent physiotherapy with ultrasound, laser and interferential currents. The second group was subjected to USGET therapy. The Victorian Institute of Sports Assessment for Patellar Tendinopathy (VISA-P) evidenced improvements in both groups, though with statistically significant better outcomes in the USGET group.

López-Royo et al.<sup>(23)</sup> postulated that there are no clinically significant differences when treatment is based on an eccentric exercises program (combined or not with electrolysis or dry needling), though their follow-up period was limited to only 22 weeks.

#### Conclusions and grade of recommendation

The current evidence warrants the use of USGET in patellar tendinopathy, combined with an eccentric exercises program. It is necessary to protocolize the indication and the methodology (in terms of intensity and the number and frequency of sessions), as well as to demonstrate its superiority versus other techniques that stimulate tissue repair.

Grade of recommendation: B.

#### Shockwave therapy

Shockwave therapy has been used in tendinopathies since the 1990s<sup>(24)</sup>. It has been postulated that this type of treatment exerts an analgesic and regenerative effect upon the tendon, with the observation of an increase in collagen synthesis in animal models<sup>(25)</sup>. Shockwaves are able to exert a combination of mechanical effects (through the destruction of cells and membranes) and biological actions (increasing the synthesis of proteins involved in the tissue repair process)<sup>(26)</sup>. They have been found to offer some effectiveness in treating plantar fasciitis and calcific tendinopathy of the rotator cuff<sup>(27)</sup>.

A number of randomized clinical trials have compared shockwave therapy with other treatment alternatives in the management of patellar tendinopathy. These studies have obtained heterogeneous results<sup>(28-32)</sup>. In this respect, in 2003, Peers *et al.*<sup>(28)</sup> studied 27 patients in which shockwave therapy was compared against surgery, with the observation of similar functional outcomes after 6 months of follow-up. In 2011, Zwerver *et al.*<sup>(29)</sup> compared effectiveness in 62 athletes during the competition season, and recorded no differences between the two groups.

Vetrano *et al.*<sup>(30)</sup>, in 2013, administered shockwaves to 23 patients, with the injection of autologous platelet rich plasma (PRP) in a second group of 23 subjects. Both groups showed improvement, though to a greater extent in the PRP group. In 2017, Thijs *et al.*<sup>(31)</sup> carried out a clinical trial comparing shockwaves versus placebo in 52 patients, and recorded no statistically significant differences between the two groups. The main weakness of this study was the dropout rate during the 24 weeks of follow-up.

In 2018, Cheng *et al.*<sup>(32)</sup> conducted a clinical trial comparing shockwave therapy (n = 26) versus physical therapy (n = 25), with the inclusion in the latter group of microwaves, acupuncture and ultrasound. Improvement was found to be significantly greater in the shockwave therapy group.

#### Conclusions and grade of recommendation

The current evidence on the treatment of patellar tendinopathy using shockwaves is based on heterogeneous studies, with diverse control groups and a generally limited number of patients. The studies present low evidence of good outcomes in treating chronic patellar tendinopathy; shockwave therapy therefore cannot be recommended.

Grade of recommendation: C.

#### Infiltrations

patellar tendinopathy. There is controversy as to whether infiltration should be made in the tissue lesion zone or in the surrounding area. The injections must be guided by real-time ultrasound or anatomical reference points<sup>(33)</sup>. Different types of injections can be used, as detailed below.

#### High volume

High volume image-guided injection (HVIGI) targets neovascularization visualized by doppler ultrasound. A combination of local anesthetic and saline solution is usually employed.

The mechanism of action of HVIGI is explained by the mechanical aggression (stripping) of the fluid upon the neovascularization, stretching, rupturing or occluding the neovessels and the accompanying nerve supply<sup>(34)</sup>, along with the possible toxicity of the local anesthetic through the reduction of substance P - a known neurotransmitter involved in the increased inflammatory and nociceptive response in the nerve fibers<sup>(35,36)</sup>.

The technique consists of the ultrasound-guided injection of saline solution and a local anesthetic (bupivacaine or mepivacaine) into the space between the patellar tendon and its sheath, at posterior level<sup>(37)</sup>. The injected volume should exceed 50 ml (with only 20% corresponding to the anesthetic), since the results have been shown to be better than when administering less than 30 ml<sup>(38)</sup>. No major complications have been reported with this procedure<sup>(39)</sup>.

Maffulli *et al.*<sup>(40)</sup> evaluated the efficacy of high volume injections in 32 patients with patellar tendinopathy. Seventy-two percent of the patients returned to the same level of activity as before the symptoms, and 80% described their condition as good or excellent. Posteriorly, the clinical outcomes were seen to improve with the simultaneous administration of PRP<sup>(41)</sup>. Morton *et al.*<sup>(34)</sup> obtained similar results in a combined retrospective and prospective series of cases.

Recently, Barker-Davies *et al.*<sup>(37)</sup>, in a randomized, double-blind, controlled clinical trial, recorded no significant differences between the use of HVIGI, local anesthetic without high volume, and HVIGI with corticosteroids, after 6 months of follow-up in a military population. At the end of this period, the three treatment groups showed improved pain (visual analogue scale [VAS]) and function scores (VISA-P) versus the pre-treatment phase, with no differences among the groups. Likewise, the authors recorded no differences in the thickness of the tendon or in its neovascularization after 6 months of follow-up.

#### Corticosteroids

Treatment in the form of infiltrations is one of the most widely used strategies in the conservative management of Although it is currently accepted that inflammation is not the fundamental cause of tendinopathies, the use of corticosteroids in these disorders remains a common practice. In addition to their known potent antiinflammatory action (which could play a role in the acute phase of the injury), corticosteroids affect the synthesis of extracellular matrix, the production and depositing of collagen, scar formation and tenocyte proliferation and viability, inducing cell death, tendon atrophy and favoring the formation of adherences between the tendon and the surrounding tissues<sup>(42,43)</sup>. On the other hand, they exert a vasoconstrictor effect upon the smooth muscle cells, resulting in a decrease in nitric oxide production and, possibly, a decrease in pain. Thus, corticosteroids appear to offer pain relief over the short term, though there is little evidence on their long term benefits<sup>(43-45)</sup>.

Most authors advise infiltration in the posterior peritendinous zone, due to the risk of damaging the tendon, or at the interface between Hoffa's fat pad and the patellar tendon, with the knee in full extension or slight flexion in order to expose the tendon from the medial side of the knee.

Kongsgaard *et al.*<sup>(46)</sup> compared the efficacy of methylprednisolone injection, eccentric exercises and slow resistance training in patellar tendinopathy. The results evidenced an immediate improvement of the pain and VISA-P score with all the treatment methods, though a worsening of the VISA-P score was noted at 6 months in the injection group. In 2017, Everhart *et al.*<sup>(47)</sup> carried out a systematic review of the treatment options in patellar tendinopathy, and concluded that corticosteroid injections should not be used to treat this disorder, since no benefits were observed with their use<sup>(48)</sup>.

#### Hyaluronic acid

Hyaluronic acid (HA) is one of the main components of synovial fluid and the tendinous extracellular matrix, and can be produced in the normal tendon sheath. *In vitro* and nonclinical studies have shown HA to offer useful properties for tendon healing. In addition, in clinical studies, HA has been used with promising results in tendinopathies of different locations such as the shoulder, elbow, knee and ankle<sup>(49)</sup>. High molecular weight HA has inflammatory properties and can promote tissue regeneration and favor healing of the tendon at the bone-tendon interface<sup>(50)</sup>. It has also been suggested to reduce nociceptive nerve activity<sup>(51)</sup>.

The treatment is administered as an ultrasound-guided injection, in the same way as described in the case of corticosteroids. However, the literature is variable in terms of the number and periodicity of the injections<sup>(52,53)</sup>. Allergic reactions have been reported as possible complications<sup>(39)</sup>.

Different series describe good outcomes in terms of pain relief over the short term  $^{\rm (52,54,55)}.$  On the other hand,

Kaux *et al.*<sup>(53)</sup>, in a clinical trial, compared ultrasound-guided injections of PRP versus two injections of HA, and found that both treatments may be effective: the PRP group showed significant improvement of quadriceps strength, while HA had a greater impact in terms of symptoms improvement. Recently, Frizziero and his team<sup>(56)</sup> reported good results after three injections of HA of medium molecular weight guided by ultrasound. This study reported pain relief and improvement of the VISA-P scores after 90 days of follow-up, with a decrease in vascularization and thickness of the tendon in the ultrasound and doppler ultrasound studies.

#### Platelet rich plasma

Platelet rich plasma is a fraction of autologous blood with a high content of platelets and associated growth factors that are injected at the site of muscle or tendon damage as a coadjuvant to the natural healing process.

The rationale underlying the use of PRP is that platelets are the first to reach the tissue injury site and thus have the potential to release growth factors (PDGF, TGF- $\beta$ , FGF, etc.) that play a key role in the mediation of the three healing phases: inflammation, proliferation and remodeling<sup>(57)</sup>. This matrix acts as a scaffold for the sustained release of growth factors that promote chemotaxis and angiogenesis<sup>(58)</sup>.

In general, the preparation of PRP involves the obtainment of autologous peripheral venous blood that is centrifuged in one or two steps to separate the plasma from the red cells and leukocytes<sup>(59)</sup>, though there is variability in the form of preparation and in the concentration of the platelets and leukocytes<sup>(59,60)</sup>. Although the latter are important for wound healing and for facilitating tissue repair, they could induce an undesired inflammatory response at the injection site. Formulations rich and poor in leukocytes are therefore available. There is not enough *in vivo* evidence to suggest which preparation method is best. However, it is important to understand that there are a number of methods for obtaining and preparing PRP<sup>(59)</sup>.

A number of studies have been made (summarized in **Table 2**) on the injection of PRP as treatment for patellar tendinopathies, comparing its efficacy versus other therapies, in terms of pain relief and functional improvement. Several of these studies<sup>(30,41,53)</sup> even report contradictory results in terms of pain relief and tissue healing properties<sup>(57,61)</sup>.

In a recent systematic review and meta-analysis of this subject, Barman *et al.*<sup>(62)</sup> concluded that in terms of pain relief and the functional outcomes, the injection of PRP does not afford significantly greater clinical benefit than injections without PRP in the management of patellar tendinopathy. Nevertheless, compared with shockwave

Table 2. Clinical trials and prospective cohort studies on the use of platelet rich plasma (PRP) in patellar tendinopa- thy.					
Author	Year	LE	Title	Conclusion	
Scott et al.(13)	2019	1	Platelet-Rich Plasma for Patellar Tendinopathy. A Randomized Controlled Trial of Leukocyte-Rich PRP (LR-PRP) or Leukocyte-Poor PRP (LP-PRP) versus Saline Platelet rich plasma for patellar tendinopathy. A randomized controlled trial of leukocyte-rich PRP (LR-PRP) or leukocyte-poor PRP (LP-PRP)	In combination with a rehabilitation program based on exercise, a single injection of LR-PRP or LP-PRP was not more effective than an injection of saline solution in improving the symptoms of patellar tendinopathy	

#### . ... . . . . . . . . . . (000) . .. . ...

			versus saline solution [57 patients]	
Kaux <i>et al.</i> <sup>(14)</sup> 201	2019	1	Comparison between platelet-rich plasma injections and hyaluronic acid injections in the treatment of patellar tendinopathies: a randomized trial Comparison between injections of PRP and injections of hyaluronic acid	Both PRP and hyaluronic acid can alleviate the symptoms of proximal patellar tendinopathy over the middle term. However, only PRP results in pain reduction associated to an increase in quadriceps
			in the treatment of patellar tendinopathies: a randomized clinical trial [33 patients]	strength
Dragoo et al. <sup>(1)</sup> 201	2014	1	Platelet-Rich Plasma as a Treatment for Patellar Tendinopathy. A Double-Blind, Randomized Controlled Trial PRP as treatment for patellar tendinopathy. A randomized double-blind,	A therapeutic regimen consisting of standardized eccentric exercise and the injection of leukocyte-rich PRP guided by ultrasound with dry needling accelerates
			controlled trial [23 patients]	recovery from patellar tendinopathy versus exercise and dry needling under ultrasound guidance alone, though the apparent benefits of PRP fade over time
Vetrano et al. <sup>(3)</sup> 2013	2013	1	Platelet-Rich Plasma Versus Focused Shock Waves in the Treatment of Jumper's Knee in Athletes	Therapeutic PRP injections afford better clinical outcomes over the middle term than shockwaves in the
			PRP versus focalized shockwaves in the treatment of jumper's knee in athletes [46 patients]	treatment of jumper's knee in athletes
Rodas et al. <sup>(9)</sup> 2021	2021	2	Effect of Autologous Expanded Bone Marrow Mesenchymal Stem Cells (BM-MSC) or Leukocyte-Poor Platelet-Rich Plasma (Lp-PRP) in Chronic Patellar Tendinopathy (With Gap >3 mm). Preliminary Outcomes After 6 Months of a Double-Blind, Randomized, Prospective Study	Treatment in the form of BM-MSC or Lp-PRP in combination with rehabilitation in chronic patellar tendinopathy proves effective in reducing pain and improving the activity level of physically active
			Effect of autologous expanded bone marrow mesenchymal stem cells (BM-MSC) or leukocyte-poor platelet-rich plasma (Lp-PRP) in chronic patellar tendinopathy (with gap > 3 mm). Preliminary outcomes after 6 months of a double-blind, randomized, prospective study [20 patients]	subjects. The subjects administered BM-MSC showed greater tendon structural improvement than those that received Lp-PRP
Abdelbary et al. <sup>(15)</sup>	2018	3	Ultrasound guided injection in patellar tendinopathy; clinical outcomes of platelet-rich plasma compared to high-volume injection Ultrasound guided injection in patellar tendinopathy; clinical outcomes	High-volume injections and PRP are effective in treating patellar tendinopathy unresponsive to conservative management, though in our study PRP was seen to be more effective
			of PRP compared to high-volume injection [20 patients]	
Abate <i>et al.</i> <sup>(16)</sup>	2018	3	Synergistic activity of platelet rich plasma and high volume image guided injection for patellar tendinopathy Synergistic activity of PRP and high volume image guided injection for patellar tendinopathy [54 patients]	The concomitant administration of PRP and ultrasound- guided high-volume injections influences tendon repair through different mechanisms, affording greater improvement of patellar tendinopathy. This finding is of clinical relevance, since this disease condition has a substantial impact upon patient work and sports performance.
Gosens et al. <sup>(19)</sup>	2012	3	Pain and activity levels before and after platelet-rich plasma injection treatment of patellar tendinopathy: a prospective cohort study and the influence of previous treatments Pain and activity levels before and after platelet-rich plasma injection treatment of patellar tendinopathy: a prospective cohort study and the influence of previous treatments [36 patients]	After treatment with PRP, the patients with patients showed statistically significant improvement. In addition, such improvement can be regarded as clinically significant. However, the patients that had not been previously treated with ethoxysclerol, cortisone and/or surgery showed greater improvement
Filardo et al. <sup>(12)</sup>	2010	3	Use of platelet-rich plasma for the treatment of refractory jumper's knee Use of platelet-rich plasma for the treatment of refractory jumper's knee [31 patients]	The clinical outcomes of our study are encouraging and suggest that this method may be useful for the treatment of chronic patellar tendinopathy, even in difficult cases with refractory tendinopathy in which the sole physiotherapeutic strategy had failed

LE: level of evidence; 1: randomized clinical trial; 2: randomized clinical trial (preliminary results); 3: prospective cohort studies

therapy, a significant benefit was indeed observed in favor of PRP injections. On the other hand, Andriolo et al.<sup>(63)</sup>, likewise in a systematic review and meta-analysis, concluded that eccentric exercises may be regarded as the strategy of choice over the short term, but that PRP injections can offer better and more stable outcomes over the long term, and thus may be regarded as an adequate choice for the treatment of patellar tendinopathy.

#### Mesenchymal stem cells (MSC)

Mesenchymal stem cells (MSC) have shown promising results in cardiac, neurological, autoimmune and musculoskeletal disorders. They can be obtained from bone marrow (the most widely studied and used source) or from the subcutaneous adipose tissue. Although in the past attention focused on their differentiation capacity and direct participation in the regeneration process, it has recently been shown that MSC have other and probably more important therapeutic functions in response to injuries, such as immune modulation and trophic activities<sup>(5)</sup>.

Some authors have published case series on the treatment of tendinopathies using MSC<sup>(64)</sup>. Preclinical studies of Achilles tendinopathy in animal models have reported significant benefits with the use of autologous MSC<sup>(64-66)</sup>. However, many issues related to the use of MSC have not been fully addressed, such as the timing of administration of the cells at the lesion site. Some studies appear to suggest that MSC should not be administered in the first phases of the lesion process, as this could result in undesired proinflammatory effects. In contrast, later injection could induce a desired immune suppression process leading to resolution of the lesion<sup>(5)</sup>.

Rodas *et al.*<sup>(64)</sup> recently published the first clinical study in humans on the effect of MSC in application to patellar tendinopathy. Based on their preliminary results, these authors concluded that the treatment appeared to reduce pain and improve the levels of physical activity.

#### Conclusions and grades of recommendation

The available evidence on infiltration treatment has important limitations, such as the few high level studies and the heterogeneity of the treatment strategies and forms of application. Studies with greater methodological rigor and larger sample sizes are needed, describing the indications and protocolized methodology of use, as well as comparing the different available treatments.

The literature suggests that high volume, HA and PRP injections may be regarded as a safe option for patients with severe symptoms or when noninvasive rehabilitation strategies prove unsuccessful in treating chronic patellar tendinopathy. On the other hand, we do consider that there is enough evidence not to recommend corticosteroid injections for the treatment of patellar tendinopathy, in view of the associated complications.

Lastly, in relation to MSC in patellar tendinopathy, there is still not enough evidence to establish a recommendation.

- Grades of recommendation:
- High volume, hyaluronic acid and PRP: C.
- Corticosteroids: B against their use.
- MSC: I.

#### Surgery

The surgical option should be offered after a guided and continued physiotherapy program lasting at least 12 weeks that should be followed by other nonsurgical treatments during the next 3-5 months, since it has been estimated that only 10% of all patients fail to respond to conservative management. Nevertheless, there are studies that postulate that the chances for successful surgical treatment decrease with every month of persistence of the symptoms<sup>(4,47,50,67-70)</sup>.

Surgery offers a variable success rate of between 45-100%<sup>(4,47,50,69-73)</sup>. Surgery should aim to remove the degenerative area of the tendon, usually located in its proximal and deep portion, though there have been descriptions of different isolated or combined procedures such as anterior longitudinal tenotomies (tendon shaving), perforation of the lower pole of the patella, and perforations or resection of the neovessels of the posterior aspect via arthroscopy<sup>(50,67,69,70)</sup>.

During the open procedure, a midline approach is adopted from the lower pole of the patella to the tibial tuberosity. Opening with debridement of the peritendon is carried out, performing the incision longitudinal in order to access the deep portion of the tendon at its proximal insertion. The tendon is palpated in search of areas with tendon disease which are then excised with a cold scalpel, attempting to preserve the healthy fibers and Hoffa's fat pad as much as possible. As commented above, other maneuvers are usually added, seeking to create an environment favorable to the formation of healthy tendon tissue. According to different publications, peritendon repair could compromise the outcomes, and is therefore a controversial procedure<sup>(72)</sup>.

The first description of the arthroscopic treatment of patellar tendinopathy was published in 1999<sup>(3)</sup>. In 2006, Willberg et al.<sup>(74)</sup> proposed resection of the neovessels and neural tissue of the posterior aspect of the patellar tendon through their intraoperative direct visualization, with the help of ultrasound. These authors postulated that a more aggressive therapeutic alternative could shorten the duration of treatment and thus the symptoms of the patient. Posteriorly, Lorbach et al.<sup>(75)</sup> described the release of the deep fibers of the patellar tendon at proximal level, combined with resection of the lower pole of the patella, on the premise that these fibers are damaged through entrapment with the patella at the end of flexion. The ultrasound-guided surgical technique emulates the arthroscopic procedure, with the difference that it defines the level of resection with the synoviotome according to the thickness of the contralateral tendon, measured preoperatively (Figure 1).

The patients start early physiotherapy, with free range of motion and loading, which includes the management of pain, the start of eccentric squatting on an inclined ramp<sup>(9)</sup>, and a strengthening program. A return to sports activity is allowed once at least three months of supervised rehabilitation have been completed and the strengthening exercises can be performed without pain.

Surgery of patellar tendinopathy includes different techniques. It is therefore difficult to compare the results of the published studies, in the form of case series, and which in general report improvement of pain and function, with a high percentage of patients able to return to

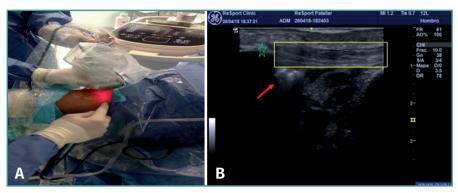

**Figure 1.** A: after creating the anterolateral and anteromedial knee portal 1 cm more lateral and more medial, respectively, resection is carried out of the neovessels and nerve tissue of the posterior aspect of the patellar tendon, as well as of the area of tendinosis and/or calcification in the posterior zone, until a tendon is obtained of the same thickness as the healthy contralateral tendon<sup>(74)</sup>. The technique requires an assistant to hold the ultrasound device while the main surgeon controls the optics and the synoviotome. B: the red arrow indicates the location of the synoviotome over the deep zone of the patellar tendon (yellow inset). The asterisk shows the distal pole of the patella.

their pre-injury level of sports, and with no reported major complications<sup>(4,12,47,67,68)</sup>.

In 2000, Coleman *et al.*<sup>(70)</sup> published a systematic review of 25 surgical treatment studies, evaluating their quality using a customized methodological scoring system. They found that in general, the quality of the studies was low. At that time there were only two prospective studies, both with a non-randomized design. Curiously, they also found the reported success rate to be inversely related to the methodological quality of the studies.

In the most recently published review (Cochrane) in 2019<sup>(76)</sup>, it was considered that only a randomized study of open surgery could offer quality evidence. The conclusions that open surgery improves patient pain, function and return to activity were regarded as recommendations based on low level evidence. In turn, the conclusion referred to the absence of adverse effects in surgery was considered to be of very low certainty. The authors considered that the indication of open surgery in patellar tendinopathy is based more on the exhaustion of other therapeutic options than on the evidence of benefit of surgery. The theoretical advantages which the arthroscopic technique could offer are extrapolated from data obtained by a study with important methodological shortcomings, such as the lack of a control group, a short duration of follow-up (only 6 months), and no contrasting of hypotheses between the pre- and postoperative results<sup>(74)</sup>.

#### Conclusions and grade of recommendation

Considering all the above, it can be affirmed that surgery appears as an aggressive solution in the face of a lack of clinical improvement following conservative management. However, the studies that endorse surgical treatment are case series that do not offer evidence of sufficient quality to establish any recommendations. In fact, the only published randomized study showed no superiority of the results versus eccentric exercise at one year of follow-up. It therefore seems logical to reserve this option for concrete cases and try to minimize surgical aggression.

Grade of recommendation: C.

#### **General conclusions**

The conservative management of patellar tendinopathy based

on physical therapy in a program of supervised eccentric exercises and stretching should be regarded as the cornerstone of treatment. In addition to the above, patients can be offered invasive techniques that induce molecular changes in the tendon, such as USGET and/or infiltrations of PRP. The use of corticosteroid infiltrations is not advised. Surgery lacks robust evidence to recommend its use, and therefore should be reserved for selected cases in which conservative management has failed.

#### **Ethical responsibilities**

**Conflicts of interest.** The authors state that they have no conflicts of interest.

**Financial support.** This study has received no financial support.

**Protection of people and animals.** The authors declare that this research has not involved human or animal experimentation.

**Data confidentiality.** The authors declare that the protocols of their work centre referred to the publication of patient information have been followed.

**Right to privacy and informed consent.** The authors declare that no patient data appear in this article.

#### References

 Abat González F, Capurro B, de Rus Aznar I, Martín Martínez A, Campos Moraes J, Sosa G. Tendinopatía rotuliana: enfoque diagnóstico y escalas de valoración funcional. Rev Esp Artrosc Cir Articul. 2021;28(3):173-82.

- Lian OB, Engebretsen L, Bahr R. Prevalence of jumper's knee among elite athletes from different sports: a cross-sectional study. Am J Sports Med. 2005 Apr;33(4):561-7.
- 3. Romeo AA, Larson RV. Arthroscopic treatment of infrapatellar tendonitis. Arthroscopy. 1999 Apr;15(3):341-5.
- Brockmeyer M, Diehl N, Schmitt C, Kohn DM, Lorbach O. Results of Surgical Treatment of Chronic Patellar Tendinosis (Jumper's Knee): A Systematic Review of the Literature. Arthroscopy. 2015 Dec;31(12):2424-9.e3.
- Abat F, Alfredson H, Cucchiarini M, et al. Current trends in tendinopathy: consensus of the ESSKA basic science committee. Part II: treatment options. J Exp Orthop. 2018 Sep 24;5(1):38.
- Challoumas D, Pedret C, Biddle M, et al. Management of patellar tendinopathy: a systematic review and network meta-analysis of randomised studies. BMJ Open Sport Exerc Med. 2021 Nov 29;7(4):e001110.
- Olivo SA, Macedo LG, Gadotti IC, Fuentes J, Stanton T, Magee DJ. Scales to assess the quality of randomized controlled trials: a systematic review. Phys Ther. 2008 Feb;88(2):156-75.
- 8. Wright JG, Einhorn TA, Heckman JD. Grades of recommendation. J Bone Joint Surg Am. 2005 Sep;87(9):1909-10.
- Young MA, Cook JL, Purdam CR, Kiss ZS, Alfredson H. Eccentric decline squat protocol offers superior results at 12 months compared with traditional eccentric protocol for patellar tendinopathy in volleyball players. Br J Sports Med. 2005 Feb;39(2):102-5.
- 10. Stanish WD, Rubinovich RM, Curwin S. Eccentric exercise in chronic tendinitis. Clin Orthop Relat Res. 1986 Jul;(208):65-8.
- Farup J, Rahbek SK, Vendelbo MH, et al. Whey protein hydrolysate augments tendon and muscle hypertrophy independent of resistance exercise contraction mode. Scand J Med Sci Sports. 2014 Oct;24(5):788-98.
- Larsson ME, Käll I, Nilsson-Helander K. Treatment of patellar tendinopathy--a systematic review of randomized controlled trials. Knee Surg Sports Traumatol Arthrosc. 2012 Aug;20(8):1632-46.
- Dimitrios S, Pantelis M, Kalliopi S. Comparing the effects of eccentric training with eccentric training and static stretching exercises in the treatment of patellar tendinopathy. A controlled clinical trial. Clin Rehabil. 2012 May;26(5):423-30.
- 14. Morath O, Beck M, Taeymans J, Hirschmüller A. Sclerotherapy and prolotherapy for chronic patellar tendinopathies - a promising therapy with limited available evidence, a systematic review. J Exp Orthop. 2020 Nov 9;7(1):89.
- Guex JJ, Allaert FA, Gillet JL, Chleir F. Immediate and midterm complications of sclerotherapy: report of a prospective multicenter registry of 12,173 sclerotherapy sessions. Dermatol Surg. 2005 Feb;31(2):123-8; discussion 128.
- Tol JL, Spiezia F, Maffulli N. Neovascularization in Achilles tendinopathy: have we been chasing a red herring? Knee Surg Sports Traumatol Arthrosc. 2012 Oct;20(10):1891-4.
- Nuhmani S, Ahsan M, Bari MA, et al. Patellar Tendinopathy-Does Injection Therapy Have a Role? A Systematic Review of Randomised Control Trials. J Clin Med. 2022 Apr 3;11(7):2006.

- Topol GA, Podesta LA, Reeves KD, Raya MF, Fullerton BD, Yeh HW. Hyperosmolar dextrose injection for recalcitrant Osgood-Schlatter disease. Pediatrics. 2011 Nov;128(5): e1121-8.
- Reeves KD, Sit RW, Rabago DP. Dextrose Prolotherapy: A Narrative Review of Basic Science, Clinical Research, and Best Treatment Recommendations. Phys Med Rehabil Clin N Am. 2016 Nov;27(4):783-823.
- 20. Minaya V. Electrolisis percutánea musculoesquelética. Tendón y bursa. Elsevier; 2020.
- Abat F, Gelber PE, Polidori F, Monllau JC, Sanchez-Ibañez JM. Clinical results after ultrasound-guided intratissue percutaneous electrolysis (EPI®) and eccentric exercise in the treatment of patellar tendinopathy. Knee Surg Sports Traumatol Arthrosc. 2015 Apr;23(4):1046-52.
- 22. Abat F, Sánchez-Sánchez JL, Martín-Nogueras AM, et al. Randomized controlled trial comparing the effectiveness of the ultrasound-guided galvanic electrolysis technique (USGET) versus conventional electro-physiotherapeutic treatment on patellar tendinopathy. J Exp Orthop. 2016 Dec;3(1):34.
- López-Royo MP, Ríos-Díaz J, Galán-Díaz RM, Herrero P, Gómez-Trullén EM. A Comparative Study of Treatment Interventions for Patellar Tendinopathy: A Randomized Controlled Trial. Arch Phys Med Rehabil. 2021 May;102(5):967-75.
- 24. Chung B, Wiley JP. Extracorporeal shockwave therapy: a review. Sports Med. 2002;32(13):851-65.
- 25. Hsu RW, Hsu WH, Tai CL, Lee KF. Effect of shock-wave therapy on patellar tendinopathy in a rabbit model. J Orthop Res. 2004 Jan;22(1):221-7.
- 26. Sems A, Dimeff R, Iannotti JP. Extracorporeal shock wave therapy in the treatment of chronic tendinopathies. J Am Acad Orthop Surg. 2006 Apr;14(4):195-204.
- Speed C. A systematic review of shockwave therapies in soft tissue conditions: focusing on the evidence. Br J Sports Med. 2014 Nov;48(21):1538-42.
- Peers KH, Lysens RJ, Brys P, Bellemans J. Cross-sectional outcome analysis of athletes with chronic patellar tendinopathy treated surgically and by extracorporeal shock wave therapy. Clin J Sport Med. 2003 Mar;13(2):79-83.
- 29. Zwerver J, Hartgens F, Verhagen E, et al. No effect of extracorporeal shockwave therapy on patellar tendinopathy in jumping athletes during the competitive season: a randomized clinical trial. Am J Sports Med. 2011 Jun;39(6):1191-9.
- Vetrano M, Castorina A, Vulpiani MC, Baldini R, Pavan A, Ferretti A. Platelet-rich plasma versus focused shock waves in the treatment of jumper's knee in athletes. Am J Sports Med. 2013 Apr;41(4):795-803.
- Thijs KM, Zwerver J, Backx FJ, et al. Effectiveness of Shockwave Treatment Combined With Eccentric Training for Patellar Tendinopathy: A Double-Blinded Randomized Study. Clin J Sport Med. 2017 Mar;27(2):89-96.
- 32. Cheng L, Chang S, Qian L, Wang Y, Yang M. Extracorporeal shock wave therapy for isokinetic muscle strength around the knee joint in athletes with patellar tendinopathy. J Sports Med Phys Fitness. 2019 May;59(5):822-7.

- 33. Abat F, Alfredson H, Campos J, et al. Ultrasound-guided versus blind interventions in patellar tendon lesions: a cadaveric study. Skeletal Radiol. 2021 May;50(5):967-72.
- 34. Morton S, Chan O, King J, et al. High volume image-guided Injections for patellar tendinopathy: a combined retrospective and prospective case series. Muscles Ligaments Tendons J. 2014 Jul 14;4(2):214-9.
- Lian Ø, Dahl J, Ackermann PW, Frihagen F, Engebretsen L, Bahr R. Pronociceptive and antinociceptive neuromediators in patellar tendinopathy. Am J Sports Med. 2006 Nov;34(11):1801-8.
- Verlinde M, Hollmann MW, Stevens MF, Hermanns H, Werdehausen R, Lirk P. Local Anesthetic-Induced Neurotoxicity. Int J Mol Sci. 2016 Mar 4;17(3):339.
- Barker-Davies RM, Nicol A, McCurdie I, et al. Study protocol: a double blind randomised control trial of high volume image guided injections in Achilles and patellar tendinopathy in a young active population. BMC Musculoskelet Disord. 2017 May 22;18(1):204.
- Wheeler PC, Mahadevan D, Bhatt R, Bhatia M. A Comparison of Two Different High-Volume Image-Guided Injection Procedures for Patients With Chronic Noninsertional Achilles Tendinopathy: A Pragmatic Retrospective Cohort Study. J Foot Ankle Surg. 2016 Sep-Oct;55(5):976-9.
- 39. Nuhmani S. Injection therapies for patellar tendinopathy. Phys Sportsmed. 2020 May;48(2):125-30.
- Maffulli N, Del Buono A, Oliva F, Testa V, Capasso G, Maffulli G. High-Volume Image-Guided Injection for Recalcitrant Patellar Tendinopathy in Athletes. Clin J Sport Med. 2016 Jan;26(1):12-6.
- Abate M, Di Carlo L, Verna S, Di Gregorio P, Schiavone C, Salini V. Synergistic activity of platelet rich plasma and high volume image guided injection for patellar tendinopathy. Knee Surg Sports Traumatol Arthrosc. 2018 Dec;26(12):3645-51.
- Peers KH, Lysens RJ. Patellar tendinopathy in athletes: current diagnostic and therapeutic recommendations. Sports Med. 2005;35(1):71-87.
- Schwartz A, Watson JN, Hutchinson MR. Patellar Tendinopathy. Sports Health. 2015 Sep-Oct;7(5):415-20.
- Coombes BK, Bisset L, Vicenzino B. Efficacy and safety of corticosteroid injections and other injections for management of tendinopathy: a systematic review of randomised controlled trials. Lancet. 2010 Nov 20;376(9754):1751-67.
- 45. Skjong CC, Meininger AK, Ho SS. Tendinopathy treatment: where is the evidence? Clin Sports Med. 2012 Apr;31(2):329-50.
- 46. Kongsgaard M, Kovanen V, Aagaard P, et al. Corticosteroid injections, eccentric decline squat training and heavy slow resistance training in patellar tendinopathy. Scand J Med Sci Sports. 2009 Dec;19(6):790-802.
- Everhart JS, Cole D, Sojka JH, et al. Treatment Options for Patellar Tendinopathy: A Systematic Review. Arthroscopy. 2017 Apr;33(4):861-72.
- 48. Dean BJ, Lostis E, Oakley T, Rombach I, Morrey ME, Carr AJ. The risks and benefits of glucocorticoid treatment for tendinopathy: a systematic review of the effects of local glucocorticoid on tendon. Semin Arthritis Rheum. 2014 Feb;43(4):570-6.
- 49. Oliva F, Marsilio E, Asparago G, Frizziero A, Berardi AC, Maffulli N. The Impact of Hyaluronic Acid on Tendon Physiology

and Its Clinical Application in Tendinopathies. Cells. 2021 Nov 9;10(11):3081.

- 50. Figueroa D, Figueroa F, Calvo R. Patellar Tendinopathy: Diagnosis and Treatment. J Am Acad Orthop Surg. 2016 Dec;24(12):e184-e192.
- 51. Gomis A, Miralles A, Schmidt RF, Belmonte C. Nociceptive nerve activity in an experimental model of knee joint osteoarthritis of the guinea pig: effect of intra-articular hyaluronan application. Pain. 2007 Jul;130(1-2):126-36.
- Fogli M, Giordan N, Mazzoni G. Efficacy and safety of hyaluronic acid (500-730kDa) Ultrasound-guided injections on painful tendinopathies: a prospective, open label, clinical study. Muscles Ligaments Tendons J. 2017 Sep 18;7(2):388-95.
- 53. Kaux JF, Bornheim S, Dardenne N, et al. Comparison between platelet-rich plasma injections and hyaluronic acid injections in the treatment of patellar tendinopathies: a randomized trial. Muscles, Ligaments Tendons J. 2019;9(3):322-7.
- Muneta T, Koga H, Ju YJ, Mochizuki T, Sekiya I. Hyaluronan injection therapy for athletic patients with patellar tendinopathy. J Orthop Sci. 2012 Jul;17(4):425-31.
- 55. Kumai T, Muneta T, Tsuchiya A, et al. The short-term effect after a single injection of high-molecular-weight hyaluronic acid in patients with enthesopathies (lateral epicondylitis, patellar tendinopathy, insertional Achilles tendinopathy, and plantar fasciitis): a preliminary study. J Orthop Sci. 2014 Jul;19(4):603-11.
- 56. Frizziero A, Oliva F, Vittadini F, et al. Efficacy of ultrasound-guided hyaluronic acid injections in Achilles and patellar tendinopathies: a prospective multicentric clinical trial. Muscles, Ligaments Tendons J. 2019;9(3):305-13.
- Dragoo JL, Wasterlain AS, Braun HJ, Nead KT. Platelet-rich plasma as a treatment for patellar tendinopathy: a double-blind, randomized controlled trial. Am J Sports Med. 2014 Mar;42(3):610-8.
- Geaney LE, Arciero RA, DeBerardino TM, Mazzocca AD. The Effects of Platelet-Rich Plasma on Tendon and Ligament: Basic Science and Clinical Application. Op Tech Sports Med. 2011;19(3):160-4.
- Kia C, Baldino J, Bell R, Ramji A, Uyeki C, Mazzocca A. Platelet-Rich Plasma: Review of Current Literature on its Use for Tendon and Ligament Pathology. Curr Rev Musculoskelet Med. 2018 Dec;11(4):566-72.
- 60. Mazzocca AD, McCarthy MB, Chowaniec DM, et al. Platelet-rich plasma differs according to preparation method and human variability. J Bone Joint Surg Am. 2012 Feb 15;94(4):308-16.
- Scott A, LaPrade RF, Harmon KG, et al. Platelet-Rich Plasma for Patellar Tendinopathy: A Randomized Controlled Trial of Leukocyte-Rich PRP or Leukocyte-Poor PRP Versus Saline. Am J Sports Med. 2019 Jun;47(7):1654-61.
- 62. Barman A, Sinha MK, Sahoo J, et al. Platelet-rich plasma injection in the treatment of patellar tendinopathy: a systematic review and meta-analysis. Knee Surg Relat Res. 2022 May 4;34(1):22.
- Andriolo L, Altamura SA, Reale D, Candrian C, Zaffagnini S, Filardo G. Nonsurgical Treatments of Patellar Tendinopathy: Multiple Injections of Platelet-Rich Plasma Are a Suitable Option: A Systematic Review and Meta-analysis. Am J Sports Med. 2019 Mar;47(4):1001-18.

- 64. Rodas G, Soler-Rich R, Rius-Tarruella J, et al. Effect of Autologous Expanded Bone Marrow Mesenchymal Stem Cells or Leukocyte-Poor Platelet-Rich Plasma in Chronic Patellar Tendinopathy (With Gap >3 mm): Preliminary Outcomes After 6 Months of a Double-Blind, Randomized, Prospective Study. Am J Sports Med. 2021 May;49(6):1492-504.
- 65. Godwin EE, Young NJ, Dudhia J, Beamish IC, Smith RK. Implantation of bone marrow-derived mesenchymal stem cells demonstrates improved outcome in horses with overstrain injury of the superficial digital flexor tendon. Equine Vet J. 2012 Jan;44(1):25-32.
- 66. Smith RK, Werling NJ, Dakin SG, Alam R, Goodship AE, Dudhia J. Beneficial effects of autologous bone marrow-derived mesenchymal stem cells in naturally occurring tendinopathy. PLoS One. 2013 Sep 25;8(9):e75697.
- 67. Ferretti A, Conteduca F, Camerucci E, Morelli F. Patellar tendinosis: a follow-up study of surgical treatment. J Bone Joint Surg Am. 2002 Dec;84(12):2179-85.
- Bahr R, Fossan B, Løken S, Engebretsen L. Surgical treatment compared with eccentric training for patellar tendinopathy (Jumper's Knee). A randomized, controlled trial. J Bone Joint Surg Am. 2006 Aug;88(8):1689-98.
- 69. Maffulli N, Oliva F, Maffulli G, King JB, Del Buono A. Surgery for unilateral and bilateral patellar tendinopathy: a seven year comparative study. Int Orthop. 2014 Aug;38(8):1717-22.

- Coleman BD, Khan KM, Maffulli N, Cook JL, Wark JD. Studies of surgical outcome after patellar tendinopathy: clinical significance of methodological deficiencies and guidelines for future studies. Victorian Institute of Sport Tendon Study Group. Scand J Med Sci Sports. 2000 Feb;10(1):2-11.
- Gill TJ 4th, Carroll KM, Hariri S. Open Patellar Tendon Debridement for Treatment of Recalcitrant Patellar Tendinopathy: Indications, Technique, and Clinical Outcomes After a 2-Year Minimum Follow-up. Sports Health. 2013 May;5(3):276-80.
- 72. Kaeding CC, Pedroza AD, Powers BC. Surgical treatment of chronic patellar tendinosis: a systematic review. Clin Orthop Relat Res. 2007 Feb;455:102-6.
- Stuhlman CR, Stowers K, Stowers L, Smith J. Current Concepts and the Role of Surgery in the Treatment of Jumper's Knee. Orthopedics. 2016 Nov 1;39(6):e1028-e1035.
- 74. Willberg L, Sunding K, Ohberg L, Forssblad M, Alfredson H. Treatment of Jumper's knee: promising short-term results in a pilot study using a new arthroscopic approach based on imaging findings. Knee Surg Sports Traumatol Arthrosc. 2007 May;15(5):676-81.
- Lorbach O, Diamantopoulos A, Paessler HH. Arthroscopic resection of the lower patellar pole in patients with chronic patellar tendinosis. Arthroscopy. 2008 Feb;24(2):167-73.
- Dan M, Phillips A, Johnston RV, Harris IA. Surgery for patellar tendinopathy (jumper's knee). Cochrane Database Syst Rev. 2019 Sep 23;9(9):CD013034.